VEERLA VINODHA

09/04/2021 12:07:26

56 Years

Female

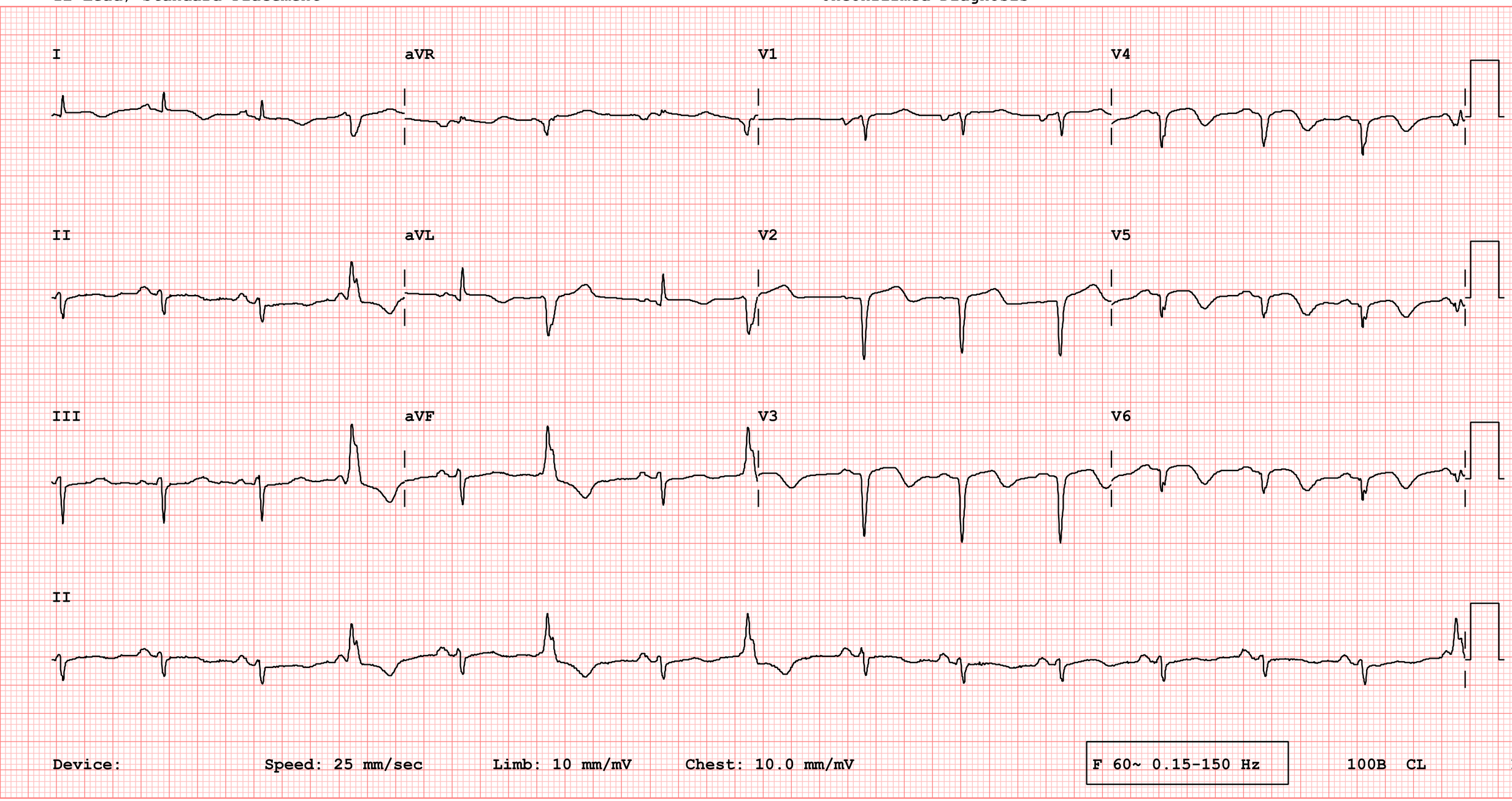
SRINIVASA HEART CENTRE,HNK,WGL.

Rate	85	. SINUS RHYTHM.....normal P axis, V-rate 50- 99
RR	706	. VENTRICULAR PREMATURE COMPLEX.....V complex w/ short R-R interval
PR	143	. ABERRANT CONDUCTION OF SV COMPLEX(ES).....aberrant shape, PR 80-220
QRSD	84	. PROBABLE LEFT ATRIAL ENLARGEMENT.....P >50mS, <-0.10mV V1
QT	421	. LEFT ANTERIOR FASCICULAR BLOCK.....axis(240,-40), init forces inf
QTcB	501	. ANTEROLATERAL INFARCT, AGE INDETERMINATE.....Q >35mS, flat/neg T, V3-V6,I,aVL
QTcF	473	. BASELINE WANDER IN LEAD(S) V5,V6
--AXIS--		
P	59	
QRS	-58	
T	157	

- ABNORMAL ECG -

12 Lead; Standard Placement

Unconfirmed Diagnosis



Device:

Speed: 25 mm/sec

Limb: 10 mm/mV

Chest: 10.0 mm/mV

F 60~ 0.15-150 Hz

100B CL

P?